Validity of exploring a head-injured patient with a unilateral fixed dilated pupil: A case report

Usman B1, Dodo M.M2

ABSTRACT

Background: Globally, head injury is a leading cause of morbidity and mortality among the young productive age group. Expanding Extradural haematoma is potentially a life-threatening condition, and could leave a surviving patient with a life-long disability. Usually, the clinical diagnoses supported by skull X-ray showing fracture are confirmed with Computed Tomography Scan (CT Scan) when available. When CT Scan is not available but all evidence is pointing towards an Extra Dural Haematoma, can one still go ahead with the Exploration? Case Summary: We present a 27-year-old man with a 21-hour history of Motor Vehicle Accident, loss of consciousness, Lucid interval and right hemiparesis. No seizure or vomiting. Other systems were essentially normal. His Glasgow Coma Scale score was 10/15 (EO=2, BVR=3, BMR=5). He had Left-Sided Fixed Dilated Pupil (FDP). Skull X-ray revealed a left-sided comminuted fracture involving the temporal, parietal, and occipital bones. CT Scan was not available (non-functional at the time). Based on the clinical diagnoses supported by the fracture on the skull X-ray, he had an urgent Exploratory burr hole where Extra Dura Haematoma was found and evacuated. The postoperative period was uneventful. Conclusions: The availability and functionality of CT Scans are still a problem in Low and Medium Income countries. Therefore, an Exploratory burr hole to diagnose an intracranial haematoma and its evacuation may be valid.

Key words: Head injury, Extradural Haematoma, Dilated pupil, Exploratory Burr hole.

¹Neurosurgical Unit, Surgery Department, University of Maiduguri and the University of Maiduguri Teaching Hospital.

² Surgery Department, Federal Medical Centre, Yola, Adamawa state.

Corresponding Author:

Dr Usman Babagana

Address: Neurosurgical Unit, Surgery Department, University of Maiduguri and the University of Maiduguri Teaching Hospital.

Email: babaganau@yahoo.com Phone number: +2348035951137.

Introduction

Globally, traumatic brain injury is one of the leading causes of morbidity and mortality. Annually, 2% of the global population suffer Traumatic Brain Injury (TBI), and it is the major cause of death and disability among young people.1

In some patients with head injuries, Pupillary asymmetry (anisocoria) is a well-recognized sign of a probably impending cerebral herniation.^{2,3} The pupillary asymmetry (dilated pupil) arises from the loss of pupillary constriction reflex.4 The pupillary diameter under standard clinical test typically ranges from approximately 2 to 4 mm in adults.5 However, Fixed Dilated Pupils (FDP) has been defined as a pupillary diameter >4 mm and non-reactive to light.6 Secondary injuries from an expanding large intracranial haematoma may result in FDP requiring evacuation via an urgent craniotomy, mostly after confirmation following a Computed Tomography (CT Scan) of the brain.7

Mortality from an expanding haematoma was about 20-55% before the CT Scan era. However, this has improved to about 12-20%8 after CT Scan. Haematoma in the Extradural space (EDH) is potentially a life-threatening condition and without

Access this article online website:www.bornomedicaljournal.com DOI: 10.31173/bomj.bomj_2129_18

Usman B et al

proper intervention, could leave surviving patient with a life-long disability. It is estimated that intracranial haematomas (ICH) including EDH occur in 25% to 45% of severe TBI cases, 3% of moderate TBI, and 0.2% of mild TBI cases.⁹

In some developing countries like ours, issues of availability and distance to where to do a CT Scan may urgent exploration necessitate and possible evacuation of an expanding haematoma. A World Health Organisation (WHO) study reveal that there is only 1 CT Scanner per 3.5 million people in LMICs versus 1 per 64,900 people in high-income countries.¹⁰ Therefore, a lifesaving exploration may be undertaken when a haematoma is suspected clinically with the finding of a lateralizing sign (Ipsilateral dilated pupil and contralateral hemiparesis) supported by at least a radiological (Skull X-ray) evidence of fracture, especially in the temporal area. This is supported by the recommendation that patients with acute EDH in

coma (GCS score 3 – 8) with anisocoria (FDP) should undergo a surgical evacuation as soon as possible. ¹

Case Presentation

A 27-year-old, unrestrained, front seat, car passenger referred to our facility with a 21-hour history of road transport accident as a result of a burst rear tyre. Said to have lost consciousness at the site of the accident, lasted about 3 minutes, regained fully and went home thereafter. Complaint of headache and subsequently lost consciousness 15 hours after the accident (6 hours before presentation). No seizure or vomiting. Other systems were essentially normal.

He was not pale, vital signs were stable and within normal range. Head and neck findings revealed bruised left front and temporal areas. Glasgow Coma Scale (GCS) score was 10/15 (E=2, V=3, M=5), left pupil was dilated to about 6 mm and unreactive to light as shown in figure 1A below, had right hemiparesis. Other systems were essentially normal.

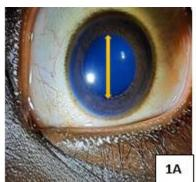

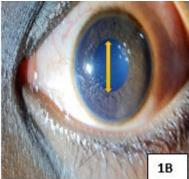

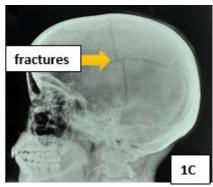

Figure 1: Above showing Pre-Operative Fixed Dilated Pupil (**1A**), the immediate post-operative constricted pupil (**1B**), following the evacuation of the EDH and a lateral view of his Skull X-ray (**1C**) showing a comminuted fracture involving the parietal, occipital and temporal bones.

Skull X-ray revealed a Left-sided comminuted fracture involving the Parietal, Occipital and Temporal bones. He could not have a brain CT Scan, as the only CT Scanner in town is in another hospital about 15 Km from ours, and was faulty at the period he presented. He was prepared for the emergency Diagnostic Exploratory Burr hole. Had temporal and parietal Exploratory burr holes, with the findings of an Extra Dural Haematoma (EDH) that was subsequently evacuated after completing a craniotomy. A reduction

in pupillary size to about 3mm was observed "ontable" immediately after the surgery as shown above in figure 1B. The post-operative period was uneventful, GCS improved to 15/15 a day after the surgery. Sutures were removed on day 10 and patient discharged home with a Glasgow Outcome Scale (GOS) of 5. He has since been followed up thrice at regular intervals with no complications.

Validity of exploring a head-injured patient

Discussion

Patient was admitted following a Road Traffic Accident(RTA), A leading cause of head injury. Road traffic accidents are the leading causes as reported by Bullock ¹ and Mezue ¹¹ in Enugu, Nigeria. Our patient presented 21 hours after the trauma. Such a delay before presentation had been reported by Mezue¹¹ from another Nigerian study where he found that only 38% of patients presented within the first 24 h of the injury.

Soon¹² had reported the presence of Extradural haematomas (EDH) in approximately 2% of all head injuries. Sheikh¹³ had reported it in 9% of comatose patients.

He had a classic history of Lucid interval characterised by loss of consciousness, regained fully before the second episode of loss of consciousness associated with the lateralising sign. These findings had been published in various reports. Mushtaq¹⁴ had reported that the deterioration in the level of consciousness and subsequent development of focal neurological deficit indicates a rapidly growing EDH.

As part of the lateralising sign, we found Fixed Dilated Pupil on the same side of the EDH. This finding had been found by Sheikh ¹³ et al in 50% of patients with EDH. However, Holden ¹⁵ had found a higher (69.6%) number of patients. A study in Nigeria by Mezue ¹¹ found that the classical presentation of the clinical feature was seen in only 25% of cases.

Although, the clinical signs suggestive of extra-axial hematomas were said not to be reliable enough to be used as the sole means of locating a lesion with precision as reported by Ortler. But when one prioritises the patient's survival, Wilson Suggested that with a very high index of clinical suspicion, an X-ray finding of a skull fracture in a patient from an area remote from a CT imaging, may be an exception to this

Skull X-ray finding of fronto – parieto - temporal skull fracture on the side of the haematoma was a very important clue to the presence of the haematoma. Alias¹8 had found that 63% of patients with EDH had associated skull fractures. However, Akanji ¹9 et al found that in 84.4% of patients with skull fracture who subsequently had CT scans, few had a haematoma in the parietal area (35.4%) and Temporal area (8.3%) only.

The role of Computed Tomography scans in early diagnosis, proper localization of hematoma and planning of surgery cannot be overemphasized.

Despite this, patient could not have further evaluation using a Computed Tomography Scan because the only CT Scanner in town was out of service. Unavailability of the Scanners (less than 200 Scanners serving a population of about 200 million) coupled with the fact that only 42.6% (Idowu²⁰) of these are found in the public institutions where it is also subsidised.

This restricted use of CT may be as a result of high costs, distance from the facility/location, and lack of awareness of the role of CT in the management of head injury by patients and their relatives as was revealed by studies conducted in Nigeria by Adeyekun²¹ and Ohaegbulam²² in Benin and Enugu respectively. Even in centres that have CT Scanner, it is available in only a few patients. Infact, Onwuchekwa²³ found that only 0.29% had CT scans done within the first 24 h of the injury.

The patient subsequently underwent an Emergency Exploratory burr hole on the Parietal and temporal region adjacent to the fracture lines, which revealed a haematoma. Had formal craniotomy and the haematoma evacuated. Findings in Low and Medium Income Countries (LMICs), where CT scanners remain largely unavailable, exploratory burr holes continue to play a significant role in both diagnosis and therapy as reported by Fatigba.²⁴ In fact, positive findings had been reported by Natarajan²⁵ and Holden¹⁵ following exploratory burr holes in 55.4% and 60.9% of cases respectively.

The post-operative period was uneventful with good recovery (Glasgow Outcome Score of 5). Favourable functional outcomes had been reported in the range of 79.2% to 83.7%, with mortalities of 12.5% and 14% respectively by Rehman²⁶ and Khan²⁷. Eaton²⁸ had reported that among head-injured patients who underwent exploratory burr holes, the mortality was lower (6.8%), compared to the patients who did not undergo exploratory burr holes (43.9%).

Notwithstanding, Negative explorations (after placing all 4 burr holes) in a resource-poor setting with no significant pathology was observed by Eaton²⁸ in about 12.4% of the patients.

Conclusion

Extradural haematoma associated with head injuries are usually suspected from clinical findings and the revelation of fracture on skull X-ray and confirmed by Computed Tomography Scan, calls for an urgent evacuation. In a resource-poor setting like ours, with



issues of availability and functionality of Computed Tomography Scans, Exploratory burr hole and subsequent evacuation of a haematoma in a patient with Fixed Dilated Pupil (FDP) may reduce the morbidity and mortality in some patients.

References

- 1. Bullock MR, et al. Surgical management of traumatic parenchymal lesions. Neurosurgery. 2006;58:S25–S46; discussion Si–Siv. PMID: 16710967.
- Sunderland S. The tentorial notch and complications produced by herniations of the brain through that aperture. Br J Surg. 1958;45:422–38.
- **3.** Reid W, Cone WV. The mechanism of fixed dilatation of the pupil: resulting from ipsilateral cerebral compression. J Am Med Assoc. 1939;112:2030–4.
- **4.** Inderbir singh. Neuroanatomy, Fundamental and Clinical. 8th edition. Jaypee; 2009:Pp133.
- **5.** Ciuffreda KJ, Joshi NR, Truong JQ. Understanding the effects of mild traumatic brain injury on the pupillary light reflex. Concussion. 2017;2(3):CNC36. Published 2017 Aug 3. doi:10.2217/cnc-2016-0029.
- Chaudhuri K, Malham GM, Rosenfeld JV. Survival of trauma patients with coma and bilateral fixed dilated pupils. Injury 2009;40(1):28-32
- Clusmann H, Schaller C, Schramm J. Fixed and dilated pupils after trauma, stroke, and previous intracranial surgery: management and outcome. J Neurol Neurosurg Psychiatry 2001;71(2):175-81.
- 8. Sanders MJ, McKenna K. Head and Facial Trauma. 2nd revised ed. Missouri: Mosby; 2001. Mosby's Paramedic Textbook. Ch. 22. [Google Scholar]
- **9.** Thurman D, Guerrero J. Trends in hospitalization associated with traumatic brain injuryJAMA.1999;282:954–957
- **10.** WHO. Global forum to improve developing country access to medical devices in World Health Organization Media Centre. Geneva, Switzerland: WHO; 2010. [Google Scholar]
- **11.** Mezue WC, Ndubuisi CA, Chikani MC, Achebe DS, Ohaegbulam SC. Traumatic extradural hematoma in enugu, Nigeria. Niger J Surg. 2012;18(2):80-84. doi:10.4103/1117-6806.103111
- **12.** Soon, W. C., Marcus, H., Wilson, M. (2016). Traumatic acute extradural haematoma Indications for surgery revisited. British Journal

- of Neurosurgery, 30(2), 233–234. doi:10.3109/02688697.2015.1119237.
- 13. Sheikh, M.W., Shahnawaz, I., Abdullah, M., Kamal, O., Naheed, R., Bushra, A., Nadeem, M. (2017) Outcomes of Evacuation Extradural Hematoma via Craniotomy under Local Anesthesia. Neuroscience & Medicine, 8, 41-45. https://doi.org/10.4236/nm.2017.83006
- 14. Mushtaq, Rehman, L., Khaleeq, S. and Zaman, K.U. (2010) Association of Outcome of traumatic Extradural Hematoma with Glasgow Coma Scale and Hematoma Size. Annals of Pakistan Institute of Medical Sciences, 6, 133-138.
- 15. Holden O. Fatigba, Alexandre S. Allodé, Kofi-M. Savi de Tové, Emile D. Mensah, Adrien M. Hodonou, Jijoho Padonou, "The Exploratory Burr Hole: Indication and Results at One Departmental Hospital of Benin", International Scholarly Research Notices, vol. 2013, Article ID 453907, 4 pages, 2013. https://doi.org/10.1155/2013/45390
- **16.** Ortler M, Langmayr JJ, Stockinger A, Golser K, Russegger L, Resch H. Prognosis of epidural hematoma: is emergency burr hole trepanation in craniocerebral trauma still justified today?]. Unfallchirurg. 1993 Dec;96(12):628-31. German. PMID: 8128256.
- 17. Wilson, M.H., Wise, D., Davies. Emergency burr holes: "How to do it". Scand J Trauma Resusc Emerg Med 20, 24 (2012). https://doi.org/10.1186/1757-7241-20-24
- **18.** Alias A, Krishnapillai R, Teng HW, Abd Latif AZ, Adnan JS. Head injury from fan blades among children. Asian J Surg. 2005 Jul;28(3):168-70. doi: 10.1016/s1015-9584(09)60335-3. PMID: 16024308.
- 19. Akanji, A. O., Akinola*, R. A., Balogun, B. O., Akano, AO., Atalabi, O. M., Akinkunmi, M. A. N., & Awosanya, G. O. G. (2015). Computerized tomography scan and head injury: The experience in a tertiary hospital in Nigeria: A cross sectional study. Medical Practice and Reviews, 6(1), 1-15. https://doi.org/10.5897/MPR.2014.0125
- Idowu BM, Okedere TA.Diagnostic radiology in Nigeria: A country report. J Glob Radiol.2020;6(1):1072.



Validity of exploring a head-injured patient

- **21.** Adeyekun AA, Obi-Egbedi-Ejakpovi EB. Computerised tomographic patterns in patients with head injury at the university of Benin teaching hospital. Niger J Clin Pract. 2013;16:19–22. [PubMed] [Google Scholar]
- 22. Ohaegbulam SC, Mezue WC, Ndubuisi CA, Erechukwu UA, Ani CO. Cranial computed tomography scan findings in head trauma patients in Enugu, Nigeria. Surg Neurol Int. 2011;2:182. [PMC free article] [PubMed] [Google Scholar]
- 23. Onwuchekwa CR, Alazigha NS. Computed tomography pattern of traumatic head injury in Niger Delta, Nigeria: A multicenter evaluation. Int J Crit Illn Inj Sci. 2017;7(3):150-155. doi:10.4103/IJCIIS.IJCIIS_6_17
- **24.** Fatigba HO, Allodé AS, Savi de Tové KM, Mensah ED, Hodonou AM, Padonou the exploratory burr hole: indication and results at one departmental hospital of benin. JISRN Surg. 2013; 2013():453907.[PubMed]

- **25.** M. Natarajan, N. Asok Kumar, and G. Jawahar, "Usefulness of exploratory burr holes in the management of severe head injury," Journal of the Indian Medical Association, vol. 87, no. 11, pp. 256–258, 1989. View at: Google Scholar
- **26.** Rehman L, Khattak A, Naseer A, Mushtaq. Outcome of acute traumatic extradural hematoma. J Coll Physicians Surg Pak. 2008 Dec;18(12):759-62. PMID: 19032889.
- 27. Khan, M.B., Riaz, M., Javed, G., Hashmi, F.A., Sanaullah, M. and Ahmed, S.I. (2013) Surgical Management of Traumatic Extradural Hematoma in Children: Experiences and Analysis from 24 Consecutively Treated Patients in a Developing Country. Surgical Neurology International, 4, 103.https://doi.org/10.4103/2152-7806.116425.
- 28. Eaton J, Hanif AB, Mulima G, Kajombo C, Charles A. Outcomes Following Exploratory Burr Holes for Traumatic Brain Injury in a Resource Poor Setting. World Neurosurg. 2017;105:257-264. doi:10.1016/j.wneu.2017.05.153

Cite this Article as: Usman B, Dodo M.M. Validity of exploring a head-injured patient with a unilateral fixed dilated pupil: A case report. **Bo Med J** 2021;18(2):1-5 **Source of Support:** Nil, **Conflict of Interest:** None declared

